

SUPPLEMENTARY MATERIAL

Figure. Upper panel: diffuse involvement of skin by PN lesions immediately before starting dupilumab treatment.

Lower panel: complete resolution of skin lesions at the 3-month follow-up visit. Only depigmented lesions on intact skin are visible.



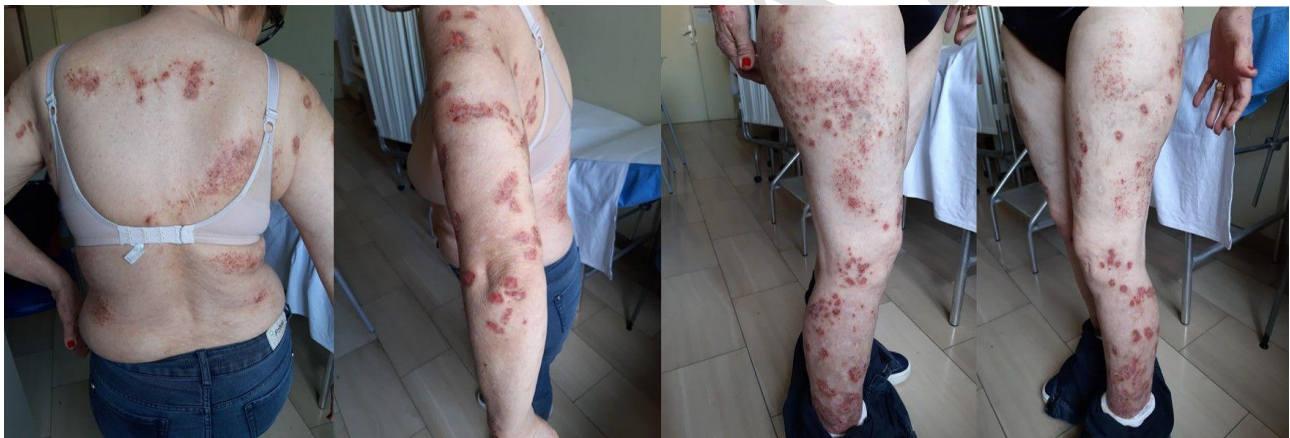

pre-dupilumab



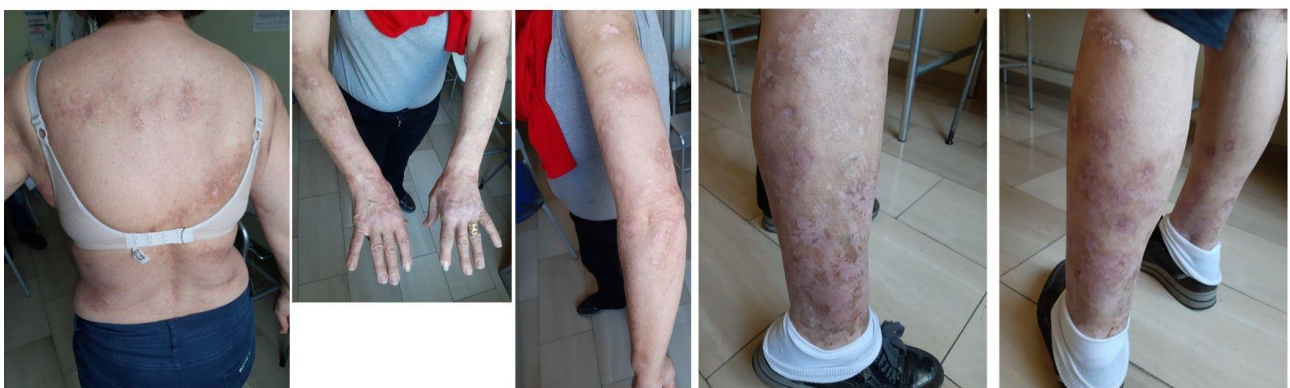

3-month follow-up during dupilumab treatment