## SUPPLEMENTARY MATERIAL

**Supplementary Figure 1**. Progression of nasal polyps assessed by endoscopy using Lildholdt's scale at baseline and after treatment with omalizumab. \* Pre-treatment endoscopy measurements were missing in 2 patients.



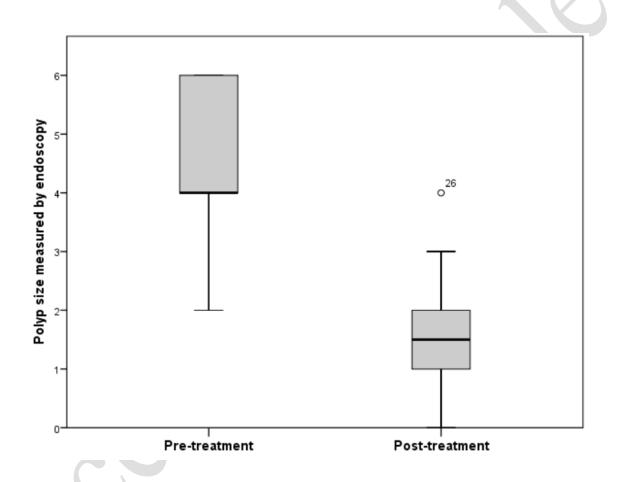

J Investig Allergol Clin Immunol 2020; Vol. 30(6) doi: 10.18176/jiaci.0602