SUPPLEMENTARY MATERIAL

Figure S1. Case #1, hyperpigmented residual lesion in left butt-cheek, 30 days after DCT with etoricoxib. DCT, drug challenge-test.



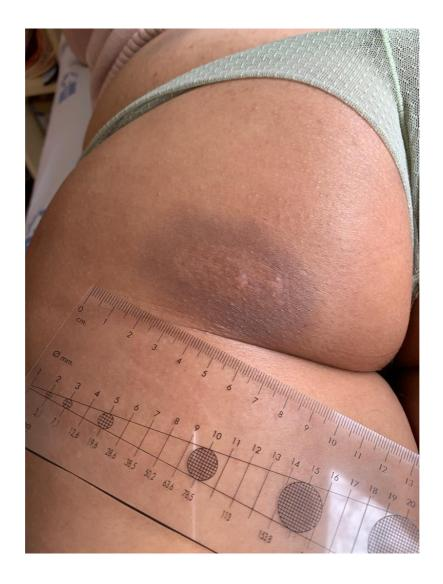

J Investig Allergol Clin Immunol 2021; Vol. 31(6): 517-519 © 2021 Esmon Publicidad doi: 10.18176/jiaci.0687