## **SUPPLEMENTARY MATERIAL**

Supplementary Figure 1. Treatment course.

The severity scores of EOM were calculated using the method of lino et al (Otol Neurotol 2012;33:1218-24). FeNO, fractional exhaled nitric oxide; ACT, asthma control test; CT, computed tomography; EOM, eosinophilic otitis media; M/D(n), n months after initiation of mepolizumab and dupilumab therapy, respectively.

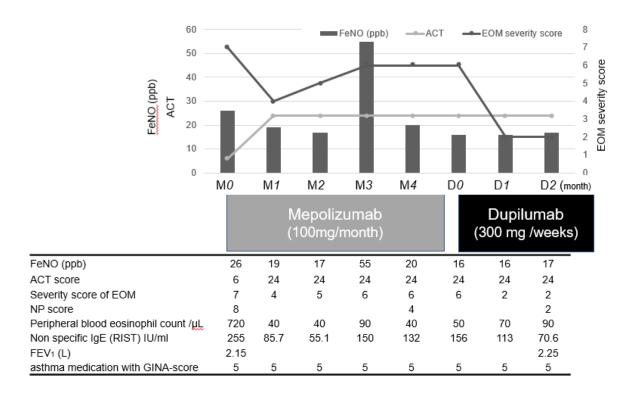

J Investig Allergol Clin Immunol 2023; Vol. 33(1): 57-58 doi: 10.18176/jiaci.0803

## Supplementary Figure 2. Tympanic membranes and sinus CT findings.

