

SUPPLEMENTARY MATERIAL**Supplementary Figure. Plaques after Botox administration.**

Circular erythematous-brownish plaques with fine superficial desquamation after two weeks of Botox® injection, located at: **(a)** left leg and **(b)** left arm.

(a)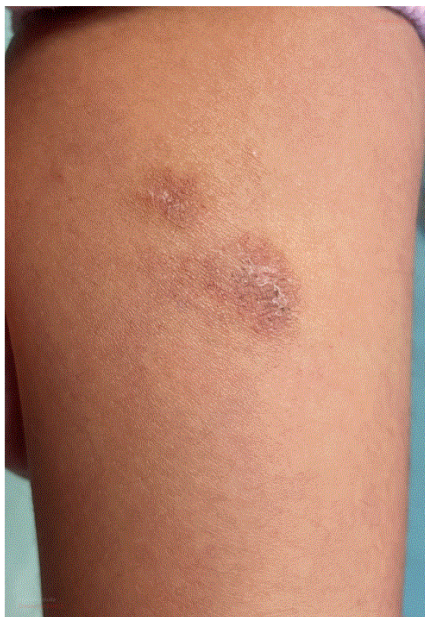 **(b)**