## SUPPLEMENTARY MATERIAL

Supplementary Figure 1. Axial lung CT scan showing multiple lesions at diagnosis (left column) and their resolution after treatment with rituximab (right column). A. Nodular lesion in the left superior lobe (white triangle) at diagnosis (left) with complete resolution upon treatment (right). B. Peripheral lesion in the left superior lobe (white arrow) with almost complete resolution upon treatment (right). C. Lesions in the right inferior lobe at diagnosis (white triangle) (left) with complete resolution upon treatment (right).

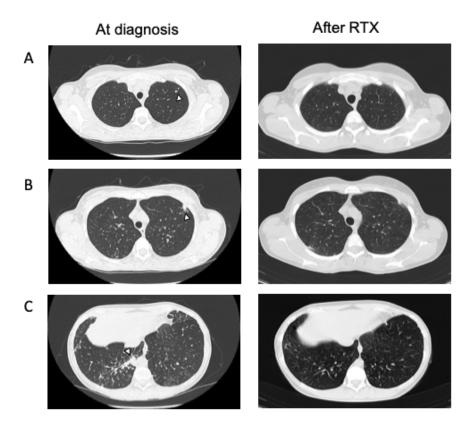

J Investig Allergol Clin Immunol 2019; Vol. 29(6): 470-471 doi: 10.18176/jiaci.0450