## **SUPPLEMENTARY MATERIAL**

Figure. Upper panel: diffuse involvement of skin by PN lesions immediately before starting dupilumab treatment.

Lower panel: complete resolution of skin lesions at the 3-month follow-up visit. Only depigmented lesions on intact skin are visible.



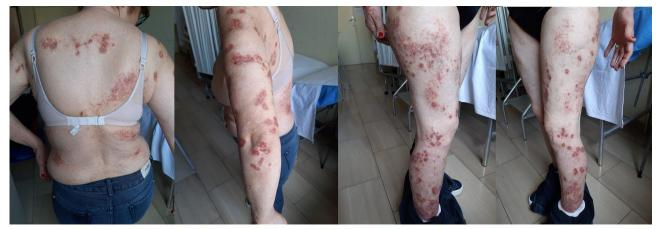

pre-dupilumab



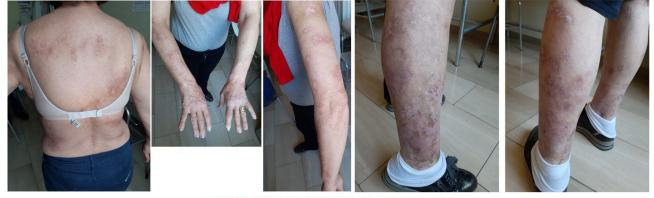

3-month follow-up during dupilumab treatment

J Investig Allergol Clin Immunol 2021; Vol. 31(2): 162-163 doi: 10.18176/jiaci.0550