SUPPLEMENTARY MATERIAL

Supplementary Figure 1. Progression of nasal polyps assessed by endoscopy using Lildholdt's scale at baseline and after treatment with omalizumab. * Pre-treatment endoscopy measurements were missing in 2 patients.

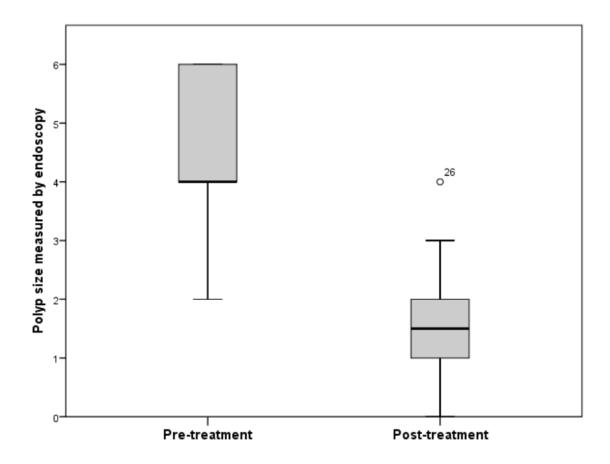

J Investig Allergol Clin Immunol 2020; Vol. 30(6): 470-472 © 2020 Esmon Publicidad doi: 10.18176/jiaci.0602